

**PATIENT WITH
ANGIOMA**
Dr. Patrick Fellus



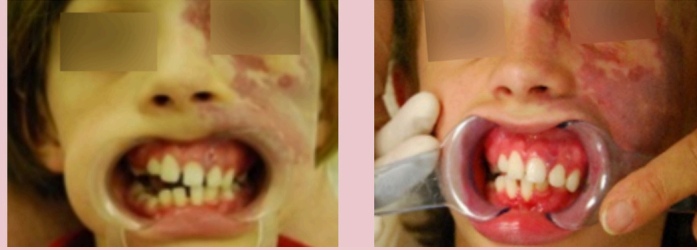

THE HYPERVASCULARIZATION OF THE LEFT SIDE STIMULATED THE GROWTH OF THE HEMIFACE AND CAUSED LINGUAL DYSPOSTURE.



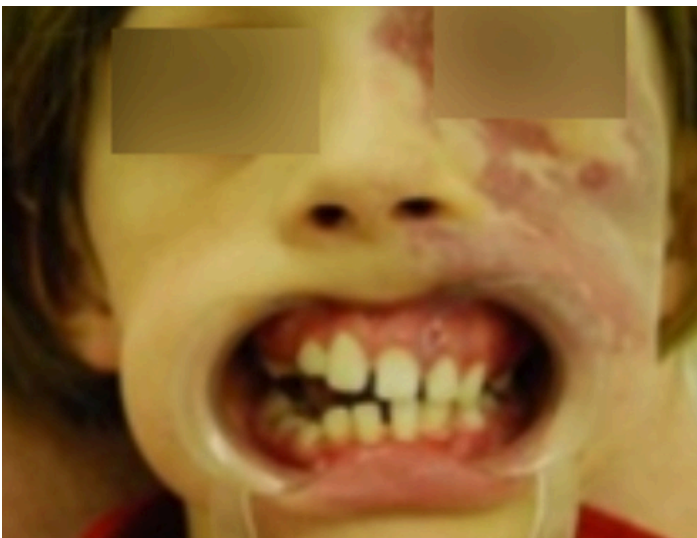

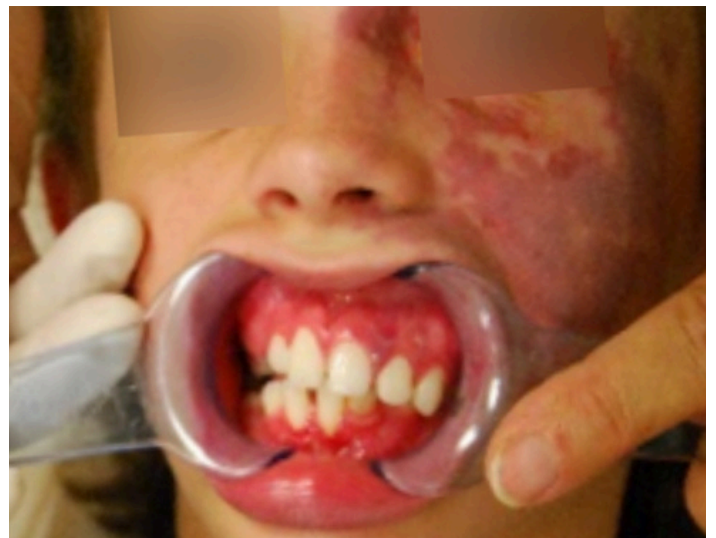

FROGGMOUTH REHABILITATION ONLY PARTIALLY CORRECTED THE DYSMORPHOSIS, BUT SUFFICIENTLY TO ALLOW BILATERAL MASTICATORY FUNCTION.



FROGGMOUTH